

BENIGN VULVAL LUMPS

SYRINGOMA

Multiple, confluent skin coloured papules. They can white, usually 1-4mm diameter but they may measure up to 2cm. This is benign tumor of the eccrine sweat glands and ducts that tend to occur in young women.



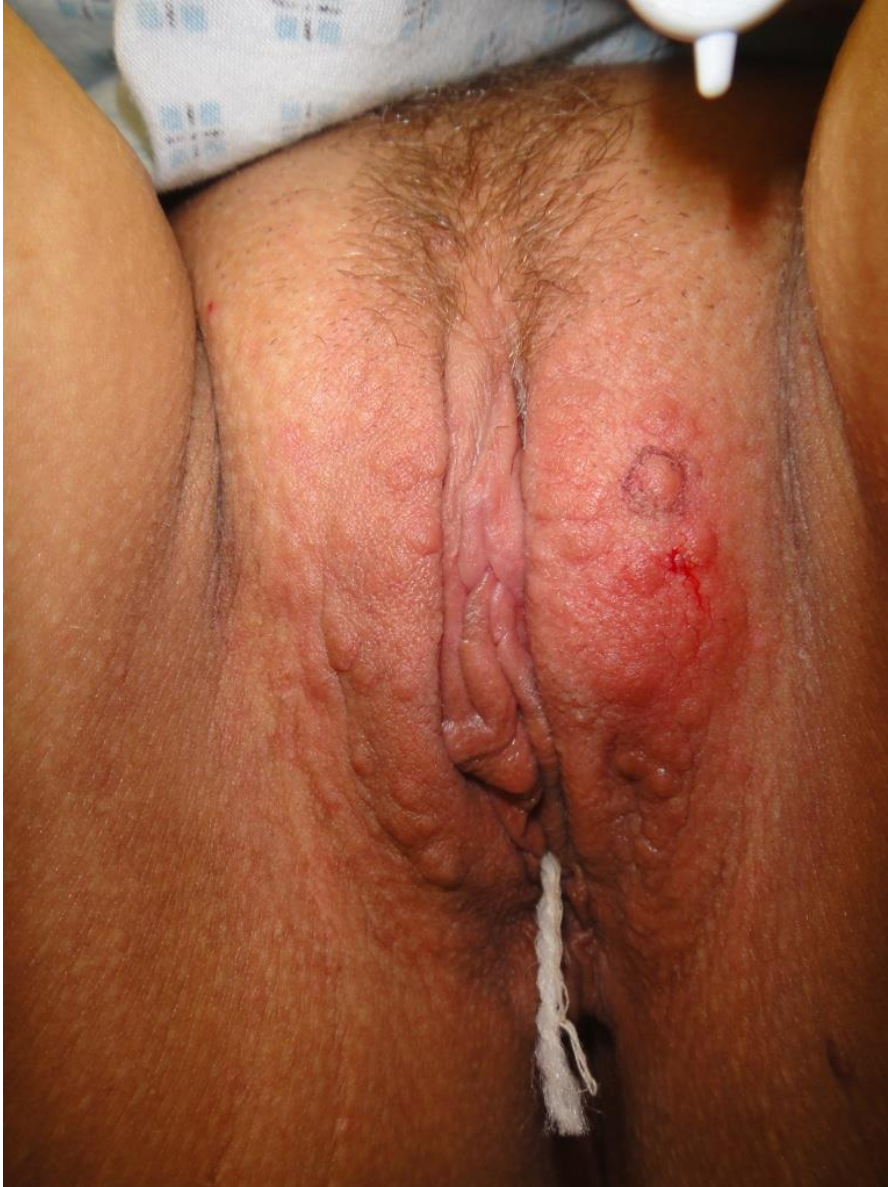

Image subject to copyright - reprinted with kind permission of the owner