

## **BENIGN VULVAL LUMPS**

### **EPIDERMOID CYSTS AND PROCIDENTIA (PROLAPSE)**

Multiple labial, smooth white noduled with complete uterovaginal prolapse.  
Prolapse treated with surgery or a ring pessary.



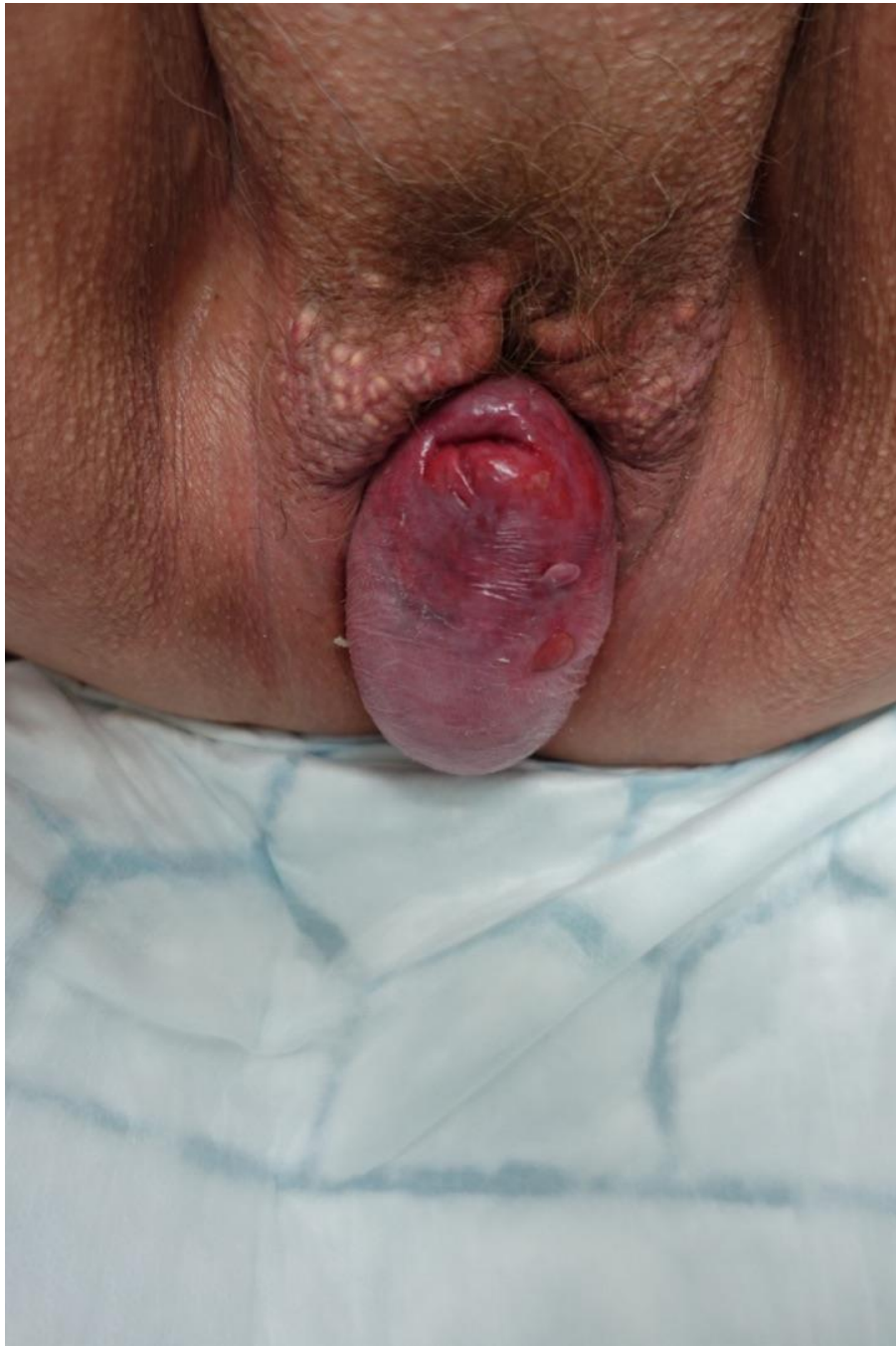

*Image subject to copyright - reprinted with kind permission of the owner*