

BENIGN VULVAL LUMPS

VULVAL LYMPHANGECTASIA (CLOSE VIEW)

Multiple papular lesions resulting from obstruction of the lymphatic channels resulting in dilatation of the lymph channels. It can be acquired or congenital. Often they can leak lymph fluid.



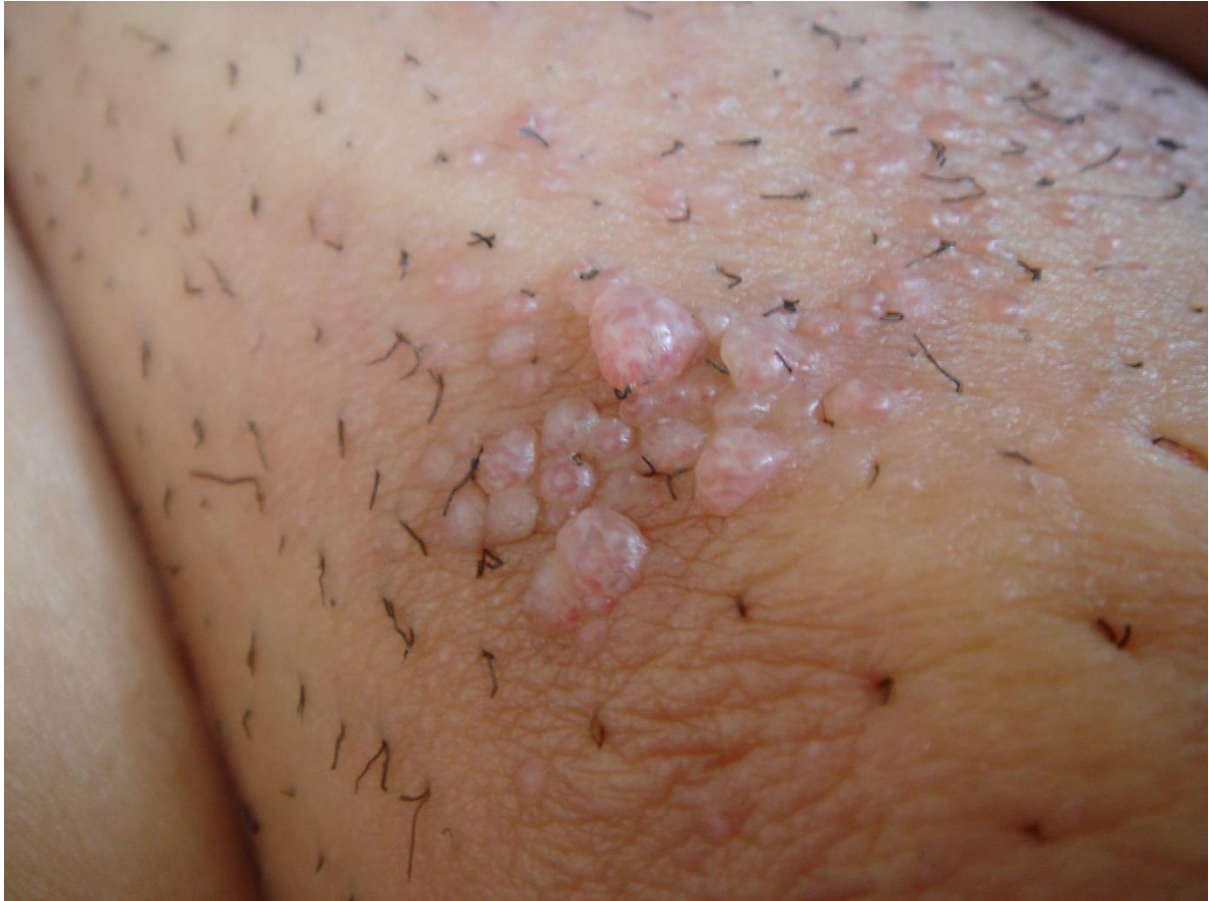

Image subject to copyright - reprinted with kind permission of the owner