

BENIGN VULVAL LUMPS

CLITORAL PSEUDOCYST AND FEMALE GENITAL MUTILATION

Well defined anterior clitoral hood lesion with scarring from FGM.



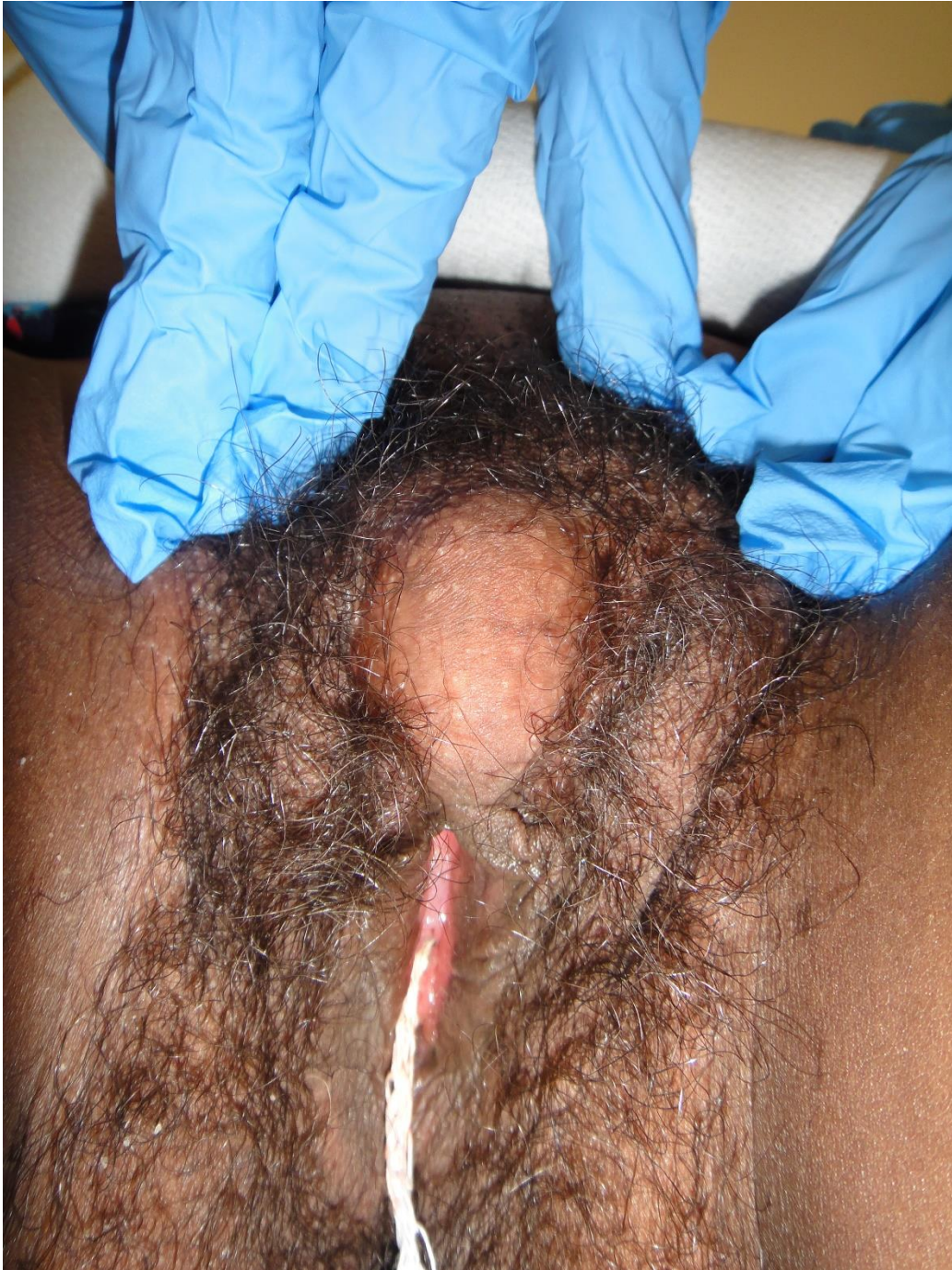

Image subject to copyright - reprinted with kind permission of the owner